

Macular Edema due to BRVO, Refractive to Bevacizumab | OcuLight® SLx

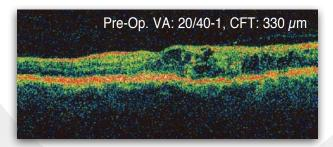

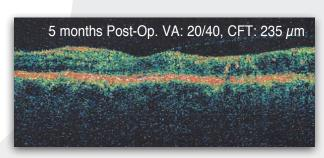

Physician: Khurram J Malik, MD | Chevy Chase, MD & Falls Church, VA

Patient: 65-year-old with macular edema due to branch retinal vein occlusion, received 9 injections of bevacizumab with positive, but short lived reduction in retinal edema. The patient also received 2 standard focal laser treatments with OCT documenting increase in retinal edema on subsequent visits.

MicroPulse Treatment Parameters

Laser | Wavelength: OcuLight® SLx | 810 nm

Spot Size on SLA: 125 µm

Contact Lens: Area Centralis

Power: 950 mW

Duration: 300 ms

Duty Cycle: 5%

Evidence of Laser Treatment on FA: None

Physician Comments: Apply low intensity/high density (contiguous pattern) treatment applications to cover the affected area, even if it includes the fovea. There is no visible laser endpoint during treatment. Rely on objective post-treatment outcome measures, i.e. VA, OCT, FA.

Treatment techniques and opinions presented in this case report are those of the author. IRIDEX assumes no responsibility for patient treatment or outcome.



Elegantly simple solutions™